

Presentation at the First Plenary Meeting
of the Advisory Committee on Acoustic
Impacts on Marine Mammals

3-5 February 2004

Bethesda, Maryland

*This presentation is the sole product of the
author(s) and does not reflect the view of the
Marine Mammal Commission or the Advisory
Committee on Acoustic Impacts on Marine
Mammals.*



Impacts of Sound on Marine Mammals: Non-auditory Physical Impacts



Dr. Sam H. Ridgway, DVM, PhD

Senior Scientist, US Navy Marine Mammal Program

SPAWAR SYSTEMS CENTER SAN DIEGO

And

Professor of Comparative Pathology
School of Medicine, University of California, San Diego

sridgway@ucsd.edu





SPAWAR
Systems Center
San Diego

Explosion Example: Churchill (DDG 81) shock trial



Small Explosion

- Distant pressure signatures
 - Multipath propagation, reflection, refraction



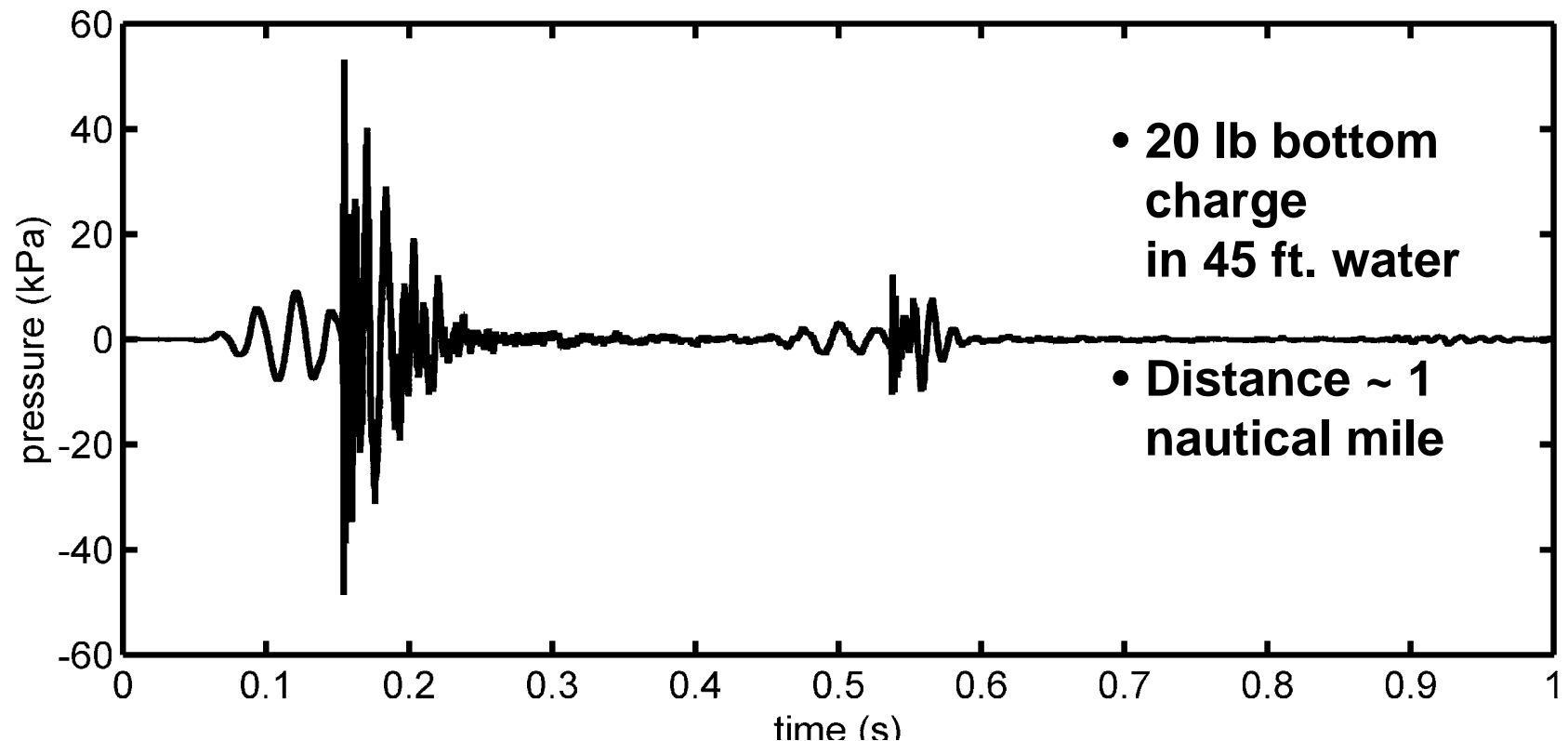

Impulse Exposure Odontocetes (watergun)

- **Finneran et al. (2002)**
- Dolphin - no MTTS at highest level
 - 227 dB re: 1 μPa (~ 30 psi, 207 kPa) peak pressure
 - 188 dB re: 1 $\mu\text{Pa}^2 \cdot \text{s}$ total energy flux
- White whale - MTTS
 - 224 dB re: 1 μPa (~ 23 psi, 160 kPa) peak pressure
 - 186 dB re: 1 $\mu\text{Pa}^2 \cdot \text{s}$ total energy flux



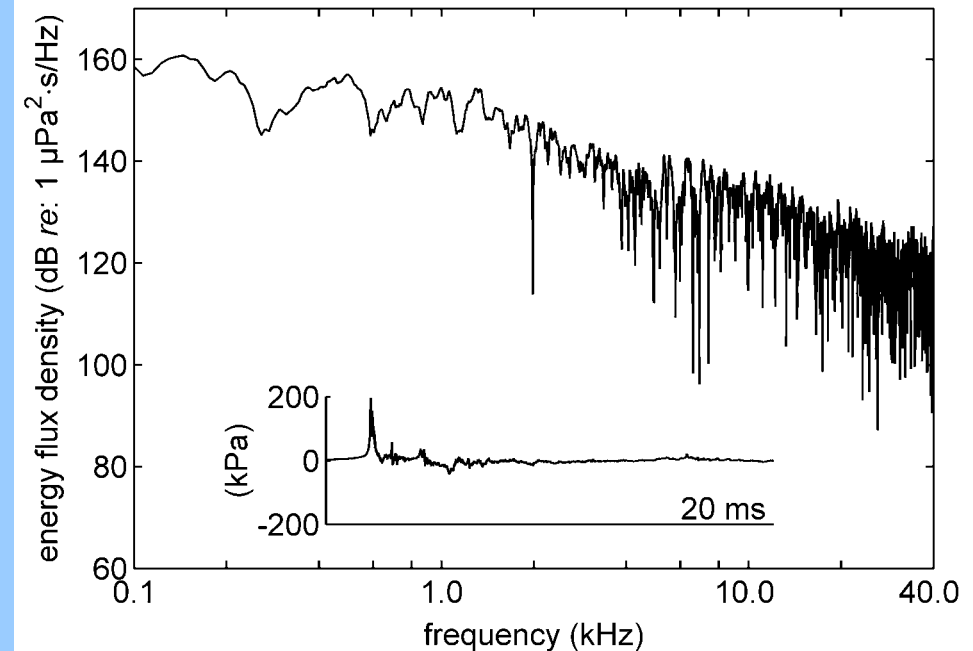

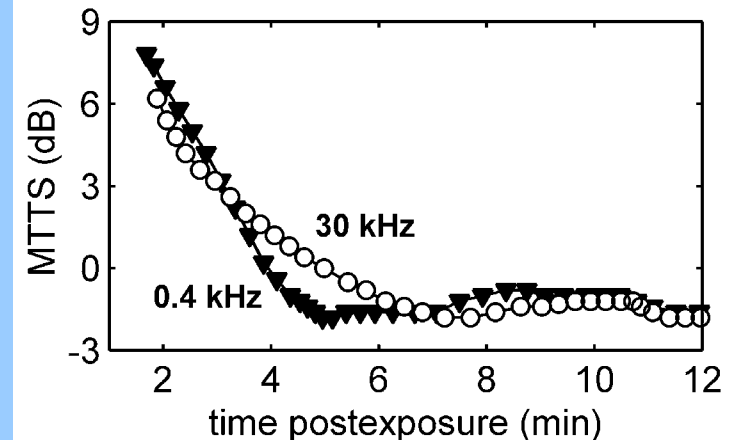

Marine Mammal TTS Data: Cetaceans

- TTS depends on sound pressure and duration
 - Shorter duration exposures require higher sound pressures for comparable effects
- Slope of -3 dB SPL per doubling of time fits existing data
 - Equivalent to an “equal-energy” line at 195 dB re 1 $\mu\text{Pa}^2\text{-s}$

A

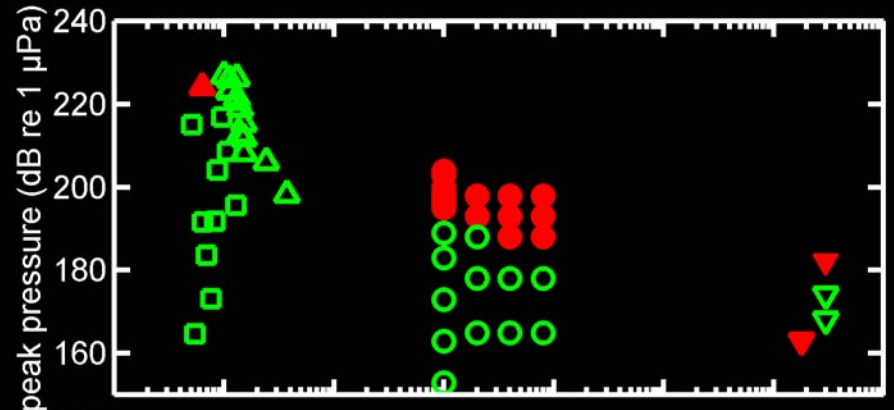

B

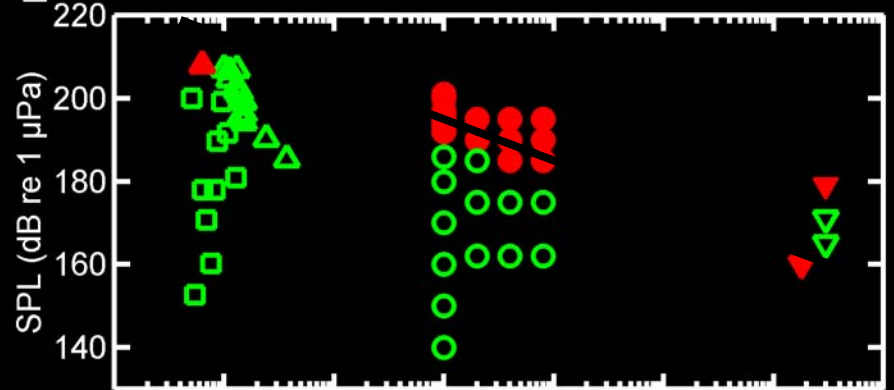

C





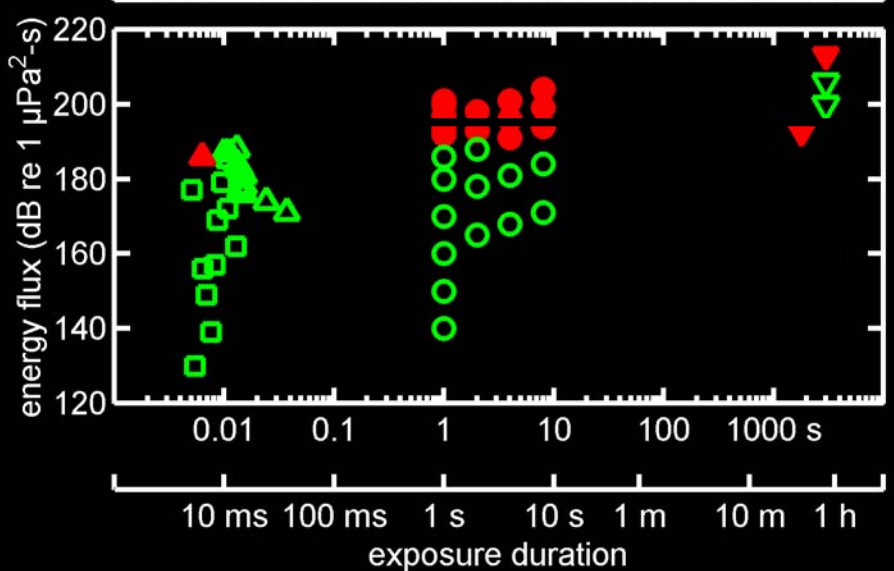

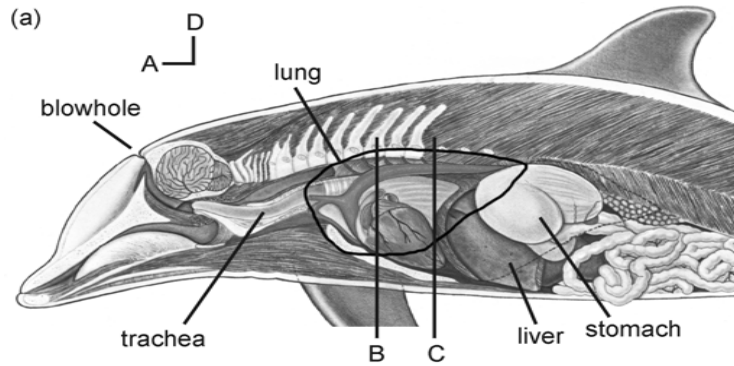

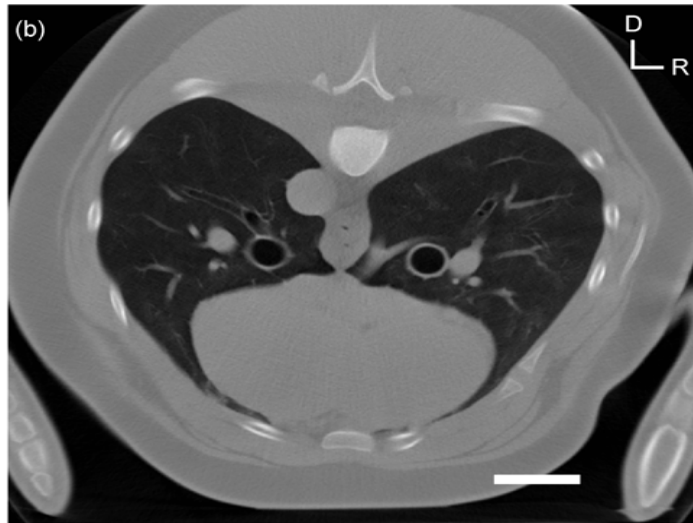

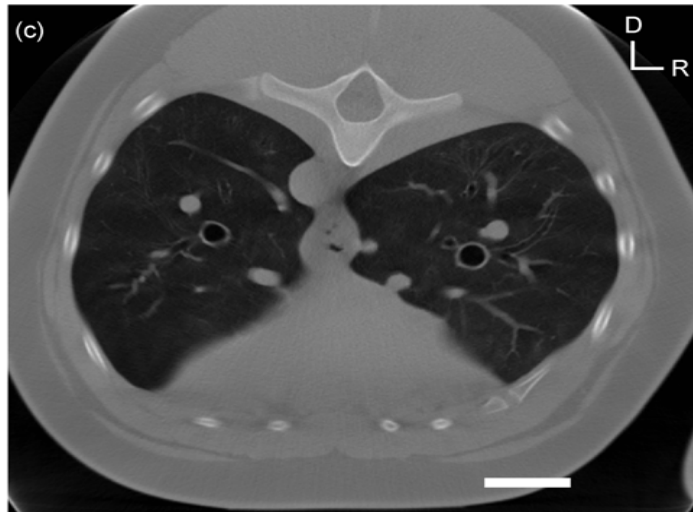

Gas in Lungs,
Sinuses, and
intestine is
Acoustically
Reflective



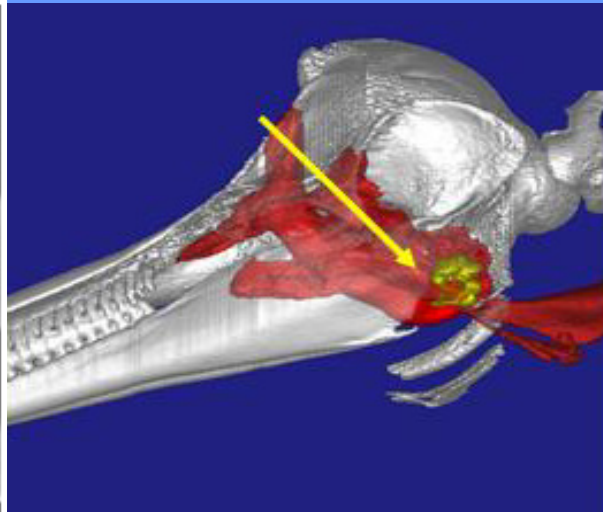

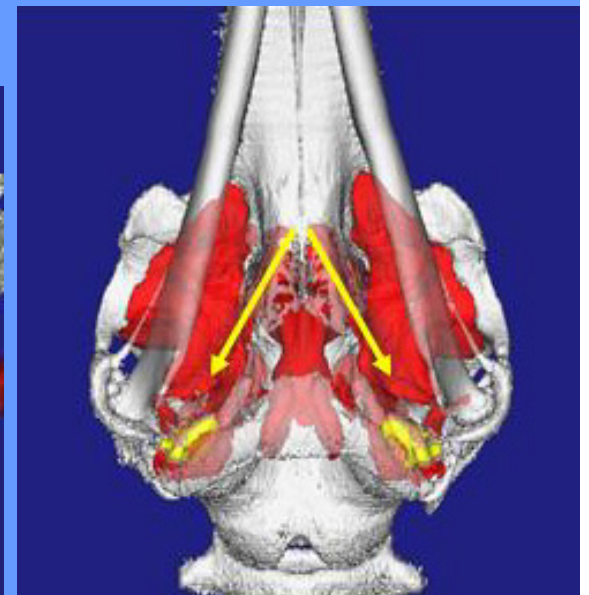

Text-fig. 1. Cast specimens of cetacean labyrinths (1.5 \times). The modiolus of cochlea is situated upright in all the drawings so that the number of turns of each may be estimated according to the reader's criteria. 1-a. *Balaenoptera musculus*; 1-b. *B. physalus*; 1-c. *B. borealis*; 2. *Megaptera*; 3. *Eubalaena*; 4. *Physeter*; 5. *Kogia*; 6. *Berardius*; 7. *Ziphius*; 8. *Globicephala*; 9. *Grampus*; 10. *Feresa*; 11. *Lagenorhynchus*; 12. *Delphinus*; 13. *Prodelphinus*; 14. *Neomeris*.

In our studies
of TTS we noticed
what may have been
a vestibular
Tullio phenomenon
for dolphins when
stimuli were around
200 dB re 1 micro-Pascal
for 1 second

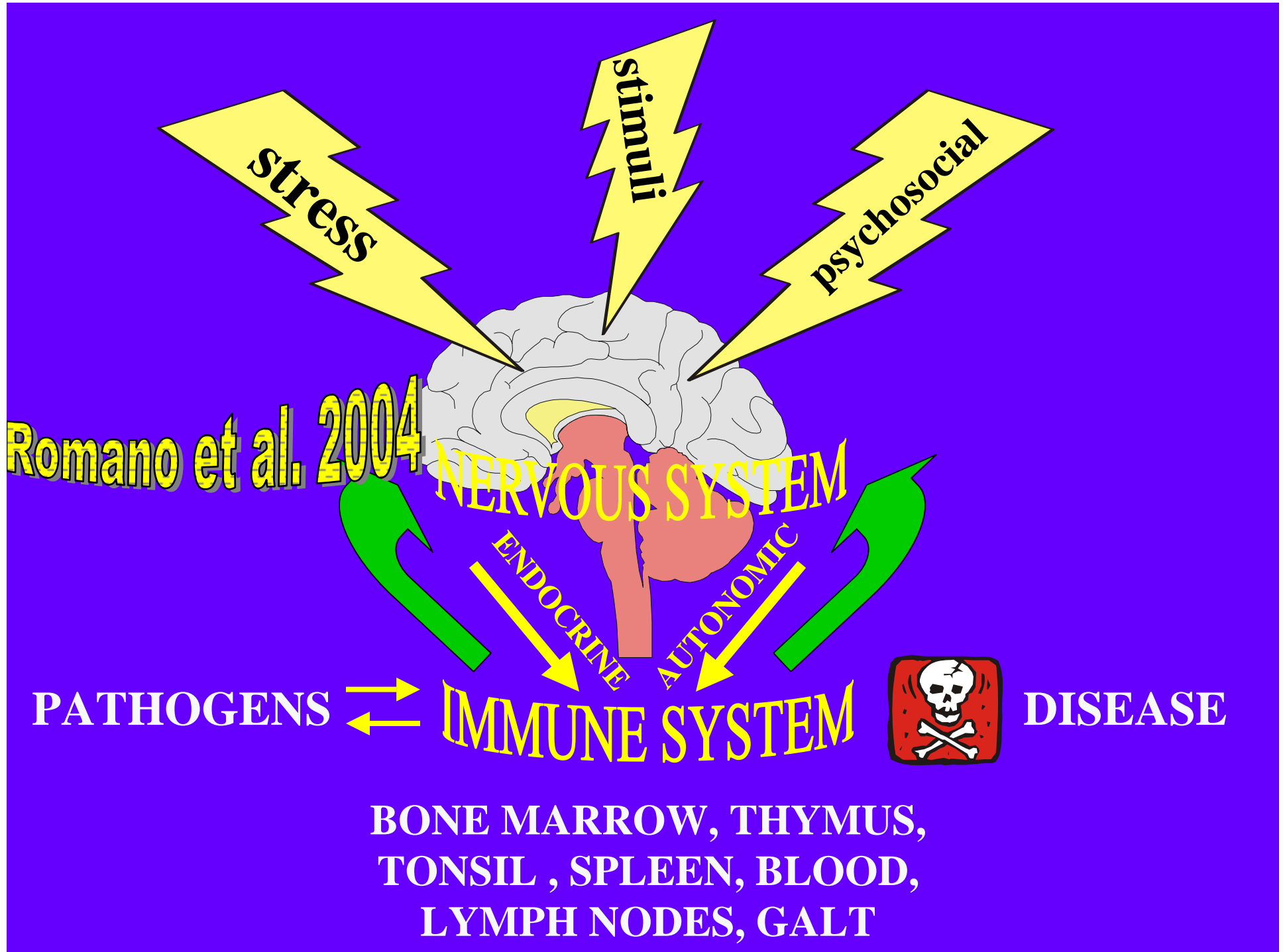

Deep Dive With Lung Full of Air Followed by Lung Air Exhalation

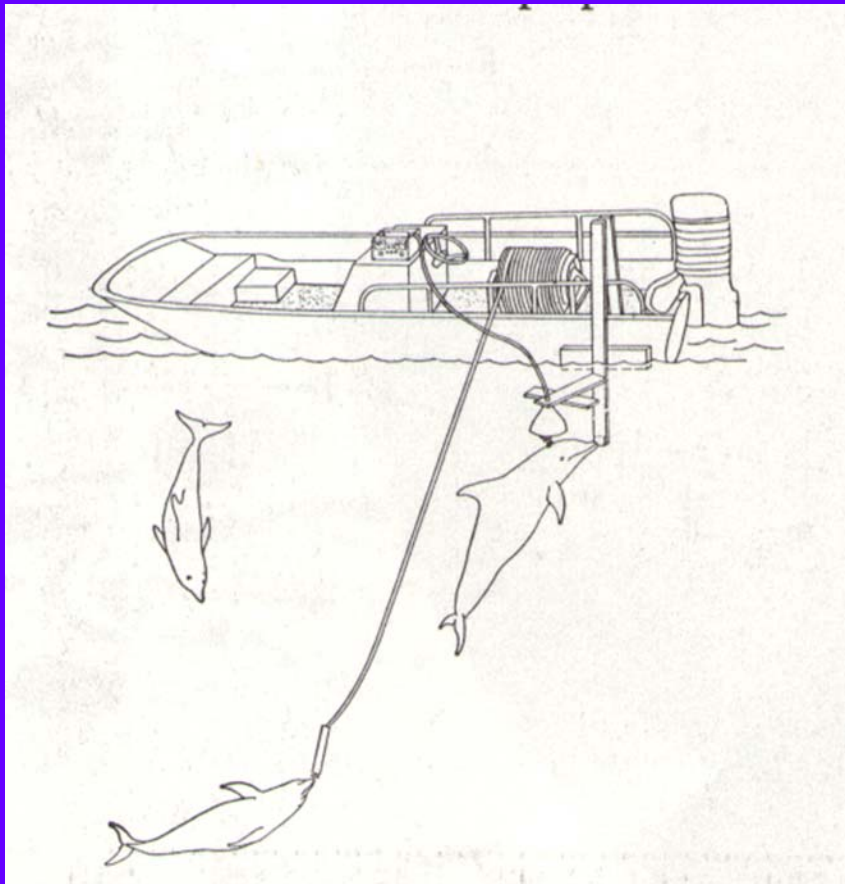

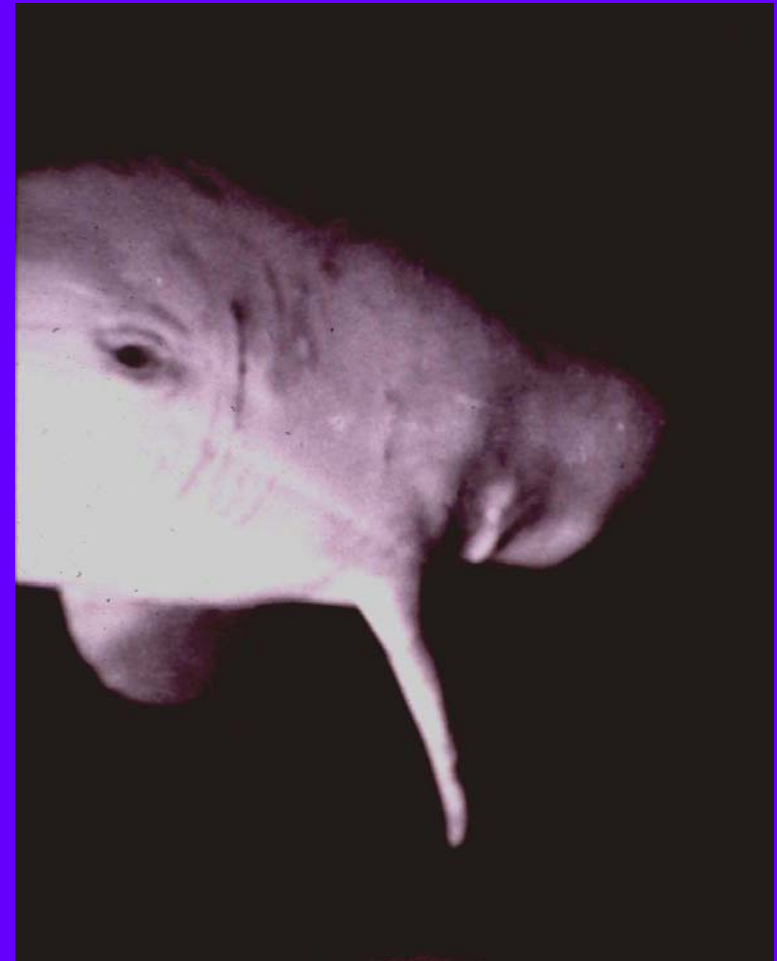

Dolphin Chest Compression at Depth

Ridgway and Howard (1979)



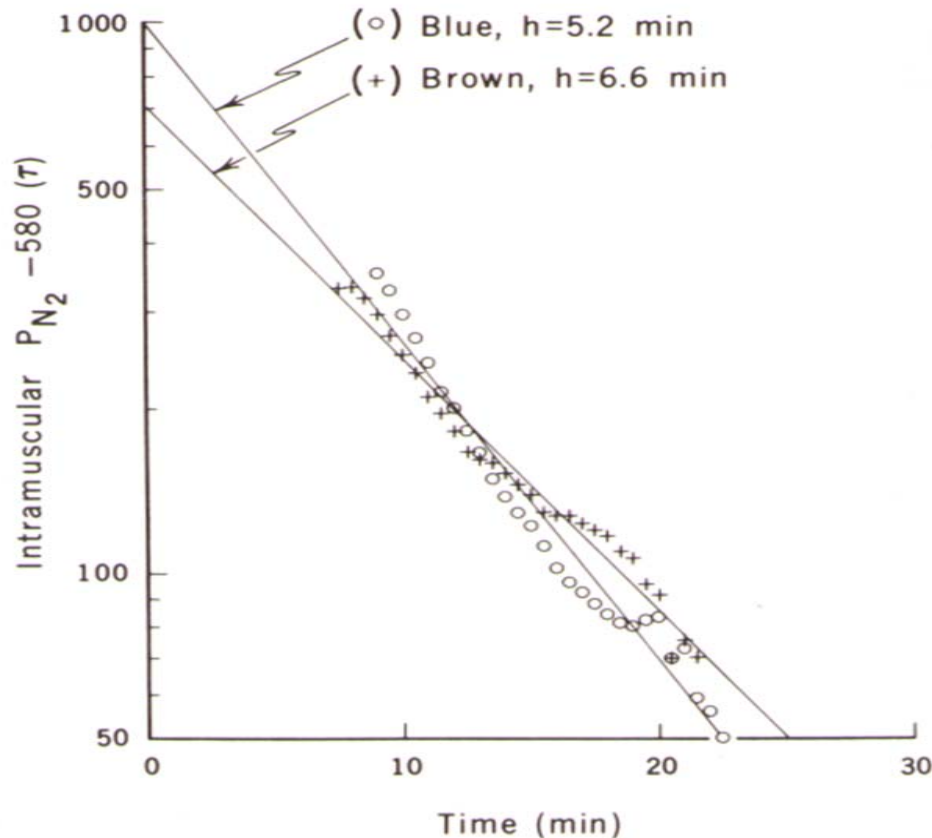

Nitrogen washout and nitrogen half-time determined through N_2 -tension measured in the muscle of dolphins following completion of a dive bout.



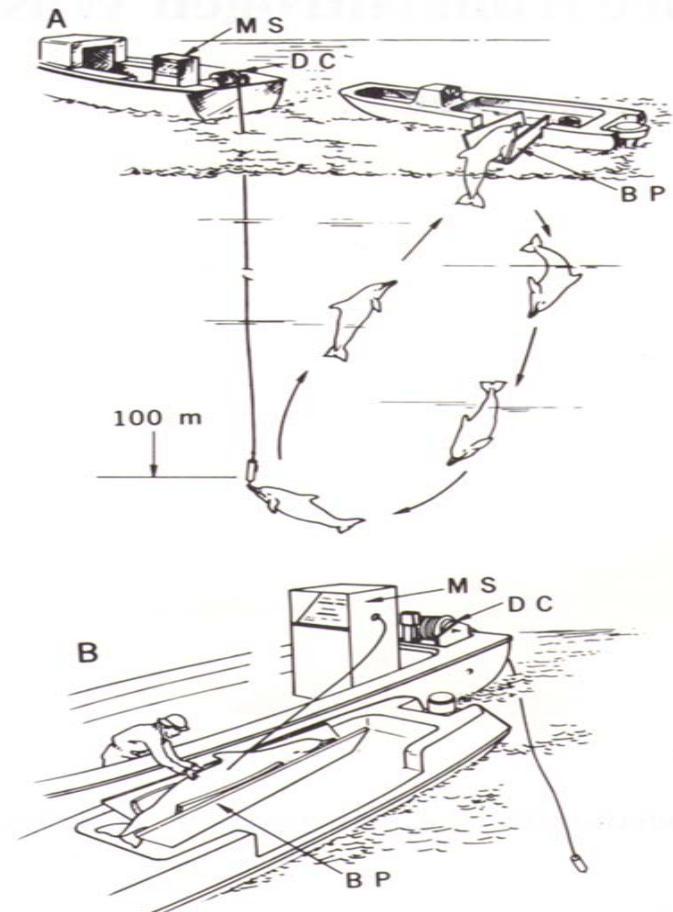

Mass spectrometer measurement of N_2 -tension in the muscle of a bottlenose dolphin following a series of dives to 100 m.

Liver diagram (Slijper, 1962) with photograph of liver “bubbles” courtesy of Paul Jepson 2003.

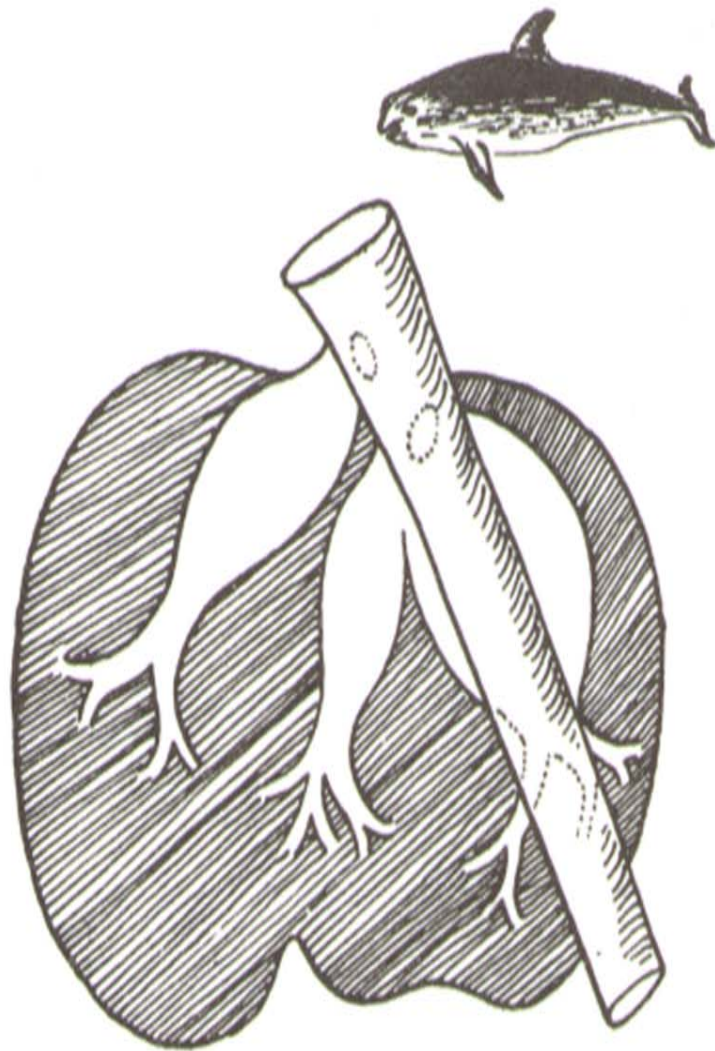

Figure 96. Highly diagrammatic rear view of the liver of Risso's Dolphin, showing position of distended hepatic veins and their connexion with the posterior vena cava. (Richards and Neuville, 1896.)



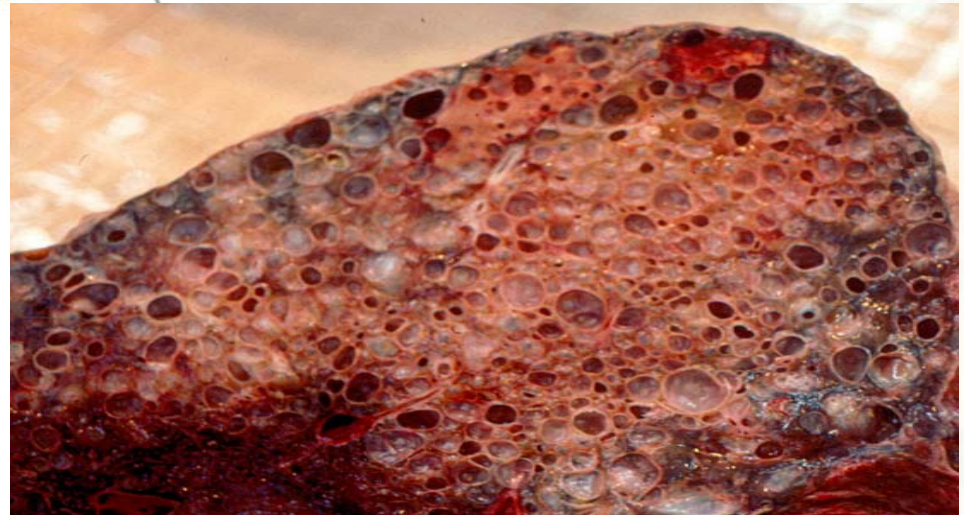

1 i r r r r r

Veins and Arteries (Slijper, 1962)

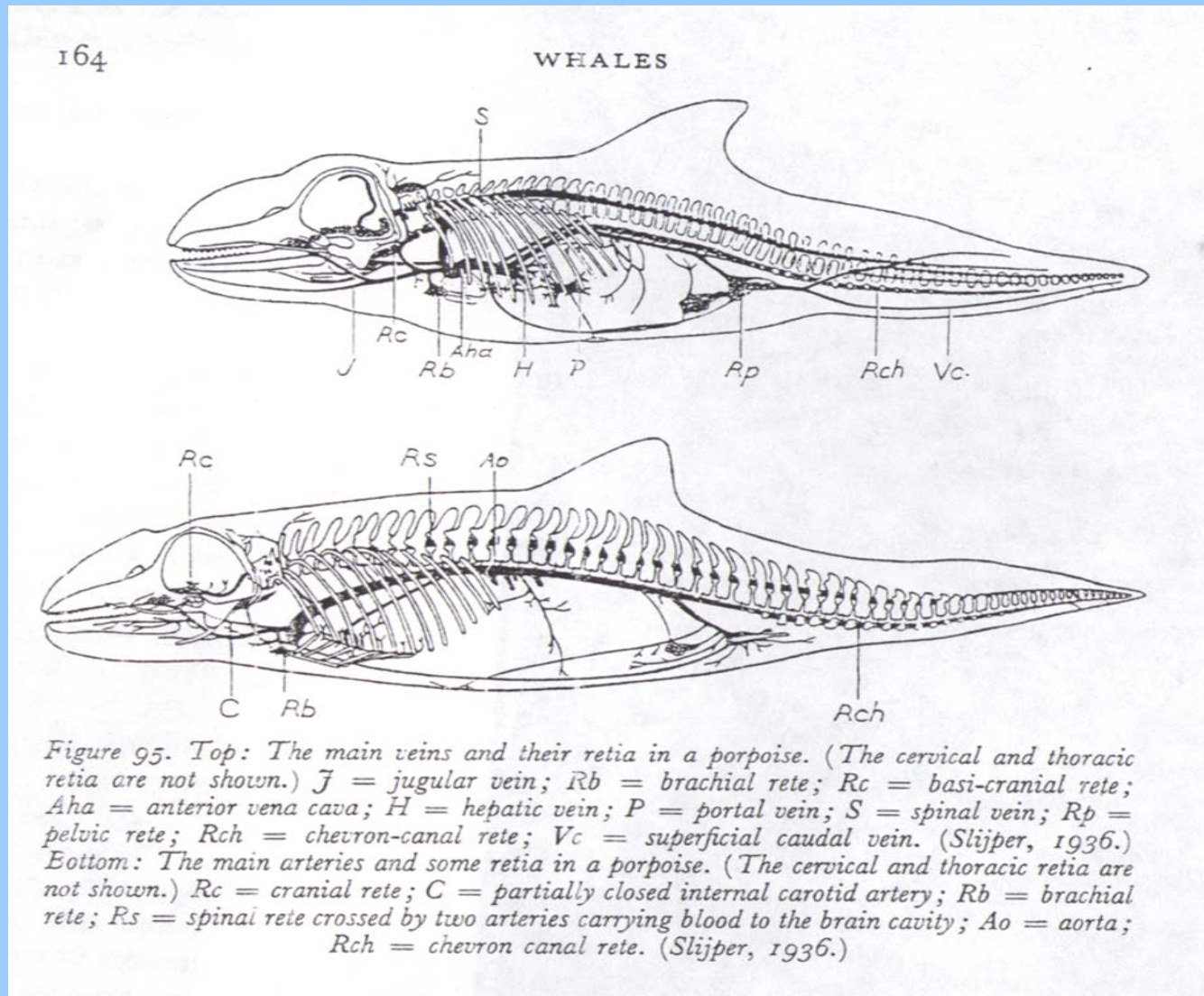

Dolphin Liver Ultrasound

Large vein (arrows) between two rib shadows is readily imaged



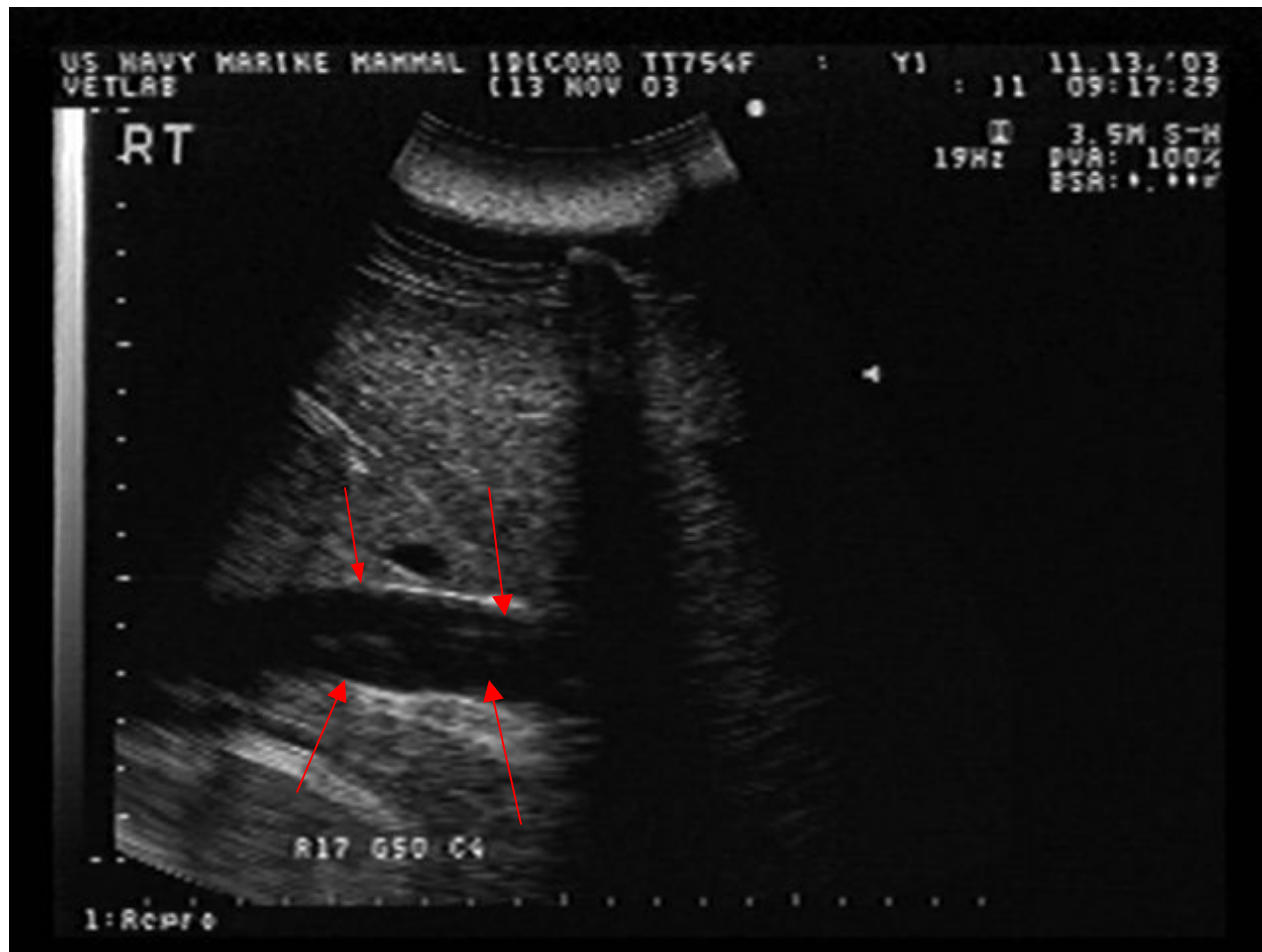

Movie:Dive Series Followed by Ultrasound Exam For Bubbles



Thanks To:

- SSC San Diego
- U. S. Navy Marine Mammal Program
- Trainers and Staff
Bill Van Bonn,
Dorian Houser,
Donald Carder,
- Jim Finneran
- Office of Naval Research
- CNO N45

